**L'URGENZA IN PEDIATRIA**

**SUL TERRITORIO  
IN PRONTO SOCCORSO  
IN REPARTO**



**SERMIG - Arsenale della Pace**

**Torino, 27-29 marzo 2014**

# **QUADRI ECOGRAFICI ... URGENTI**

**Gian A. Cibinel - Medicina d'Urgenza ASL TO3 Pinerolo (To)**  
**Gianni Delmonaco - Pediatria d'Urgenza Città della Salute Torino**

**F 9 aa**

**PV**

|                  |      |
|------------------|------|
| FC               | 134  |
| PAs              | 75   |
| PAd              | 50   |
| FR               | 38   |
| saO <sub>2</sub> | 98%  |
| FIO <sub>2</sub> | 0.21 |
| Temp             | 36.6 |
| GCS              | 15   |

## CLINICA

Dispnea e astenia in-  
gravescenti da 10 gg.

**EOP:** ottusità emitorace  
sn, con MV e FVT  
assenti



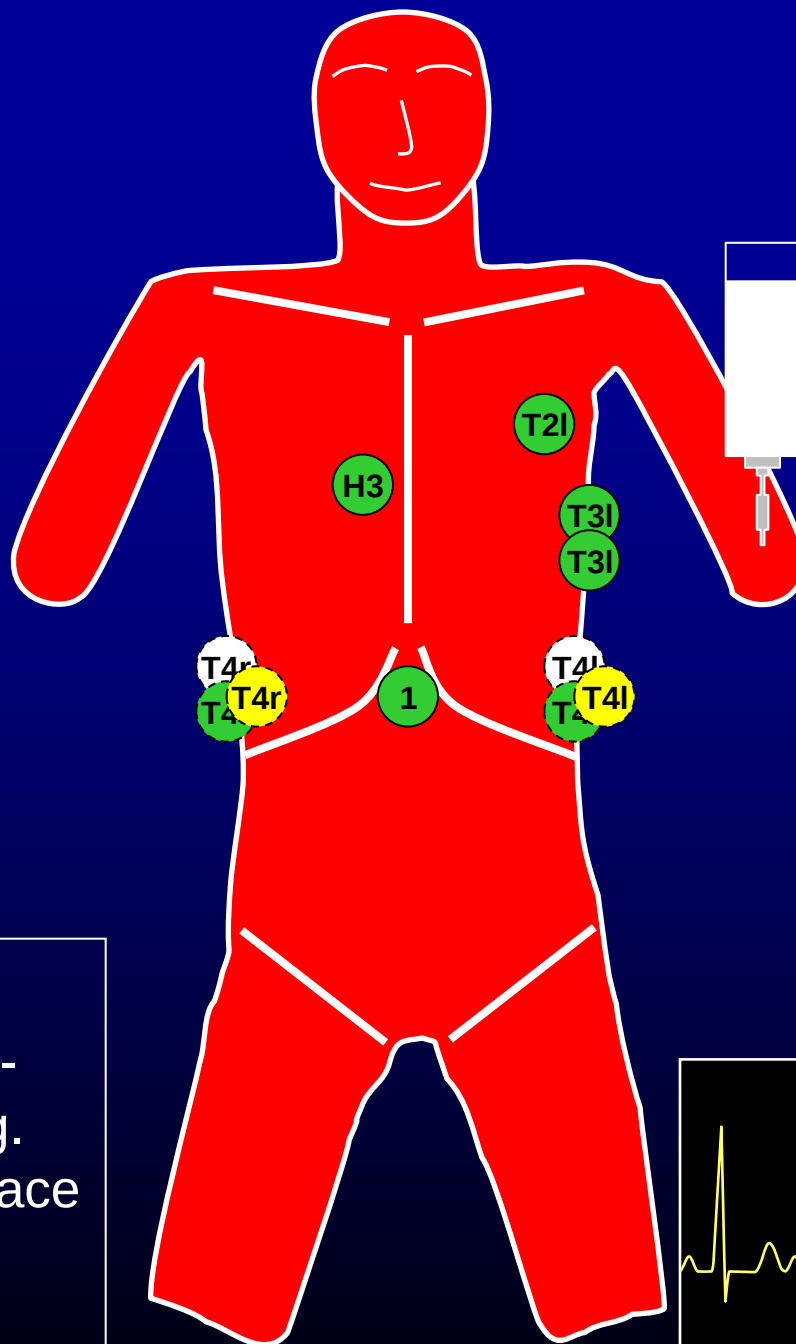

**Caso 0021**

**EGA**

|                   |      |
|-------------------|------|
| pH                | 7.44 |
| pCO <sub>2</sub>  | 28   |
| pO <sub>2</sub>   | 94   |
| HCO <sub>3</sub>  | 19   |
| DAaO <sub>2</sub> | 21   |
| P/F               | 448  |
| Na                | 143  |
| K                 | 3.4  |
| Cl                | 102  |
| AG                | 22   |



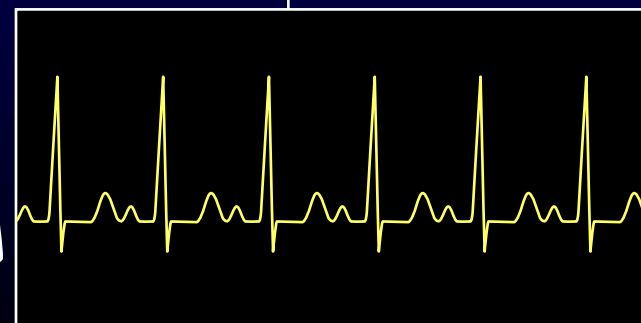

**F 13 aa**

**PV**

|                  |      |
|------------------|------|
| FC               | 130  |
| PAs              | 75   |
| PAd              | ?    |
| FR               | 38   |
| saO <sub>2</sub> | ?    |
| FIO <sub>2</sub> | 0.5  |
| Temp             | 35.7 |
| GCS              | 12   |



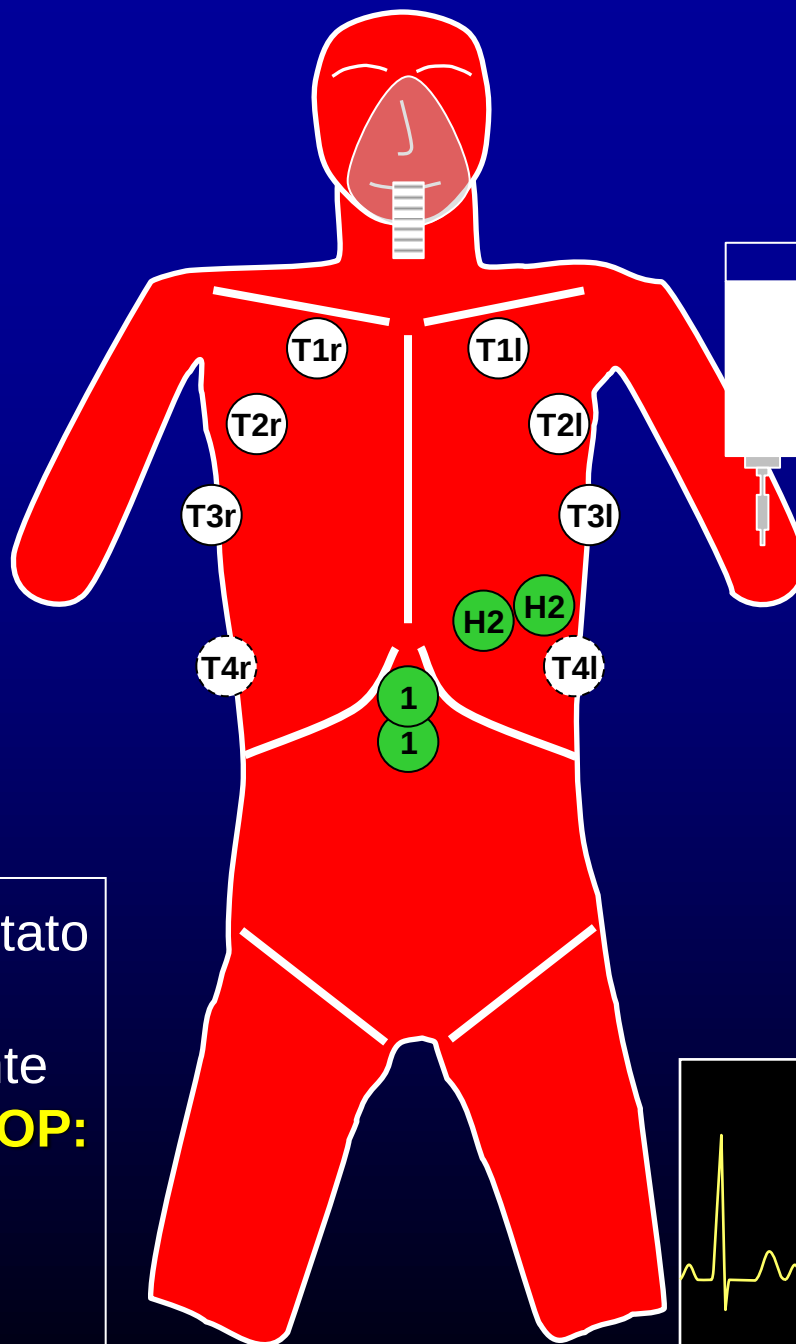

**Caso 0111**

**EGA**

|                   |      |
|-------------------|------|
| pH                | 7.19 |
| pCO <sub>2</sub>  | 35   |
| pO <sub>2</sub>   | 48   |
| HCO <sub>3</sub>  | 13.1 |
| FIO <sub>2</sub>  | 0.5  |
| DAaO <sub>2</sub> | 265  |
| P/F               | 96   |

**LAB**

|    |      |
|----|------|
| GB | 5.3  |
| Hb | 11.5 |

**CLINICA**

Stato

di prostrazione e dispnea ingravescente da 2 gg. Cianosi. **EOP:** ottusità base dx, con FVT ridotto; crepiti diffusi.

